



#### Libyan International Medical University

# Comprehensive case presentation

Presented by: Sondos S. Tarhuni

Roll No: 1054

This work was done by: **Sondos Salah Tarhuni** under the supervision of dental teaching staff at Libyan International Medical University:

- Dr. Rafiq Alkwafi
- Dr. Abdelmonem Abdelnabi
- Dr. Omar Alhuni
- Dr. Ali Bosnina
- Dr. Nada Kashbor
- Dr. Amal Alawami
- Dr. Mohammed Al Getlawi
- Dr. Marwa Al Sherksi

# Personal data

- Patient`s name: N.S.M
- Age: 34 years old
- Gender: Female
- Occupation: House-wife
- Address: Bo Aatni
- Nationality: Libyan

# **Chief Complain**

■ The patient complaining of pain at lower right area since one month.

# History of Chief Complain

- Throbbing continuous diffused pain related to lower right area exaggerated by sweets, cold, hot and chewing of non radiating nature starts severe and continue with no change in course, lasts for hours and removed by painkillers or using of mouth wash, disturbs sleep
- No history of swelling, no associated sign and symptoms and no treatment attempts.

# Medical History

- Medically fit (Not of significance)
- Systemic Review: no abnormality detected

# Dental History

- Symptomatic patient
- History of: Extraction with no complication, Restorations and Scaling.
- Patient brush her teeth once a day in the morning
- Last visit : 2 years ago

# Family History

■ History of Diabetic Mother

# Social History

- Married
- Has three children
- Not pregnant
- Diet: Variable diet
- Water consumption : 2 liter per day

#### Clinical Examinations

#### **Extra Oral**

- Face symmetry: Symmetrical
- Skin: Normal.
- TMJ: no tenderness, clicking, deviation or dislocation was detected with normal mouth opening.
- Lymph Nodes: Not palpable.
- Lips: competent.
- ► Facial Profile: Straight.

#### Intra Oral

- Oral Mucosa: Normal
- Tongue: Normal

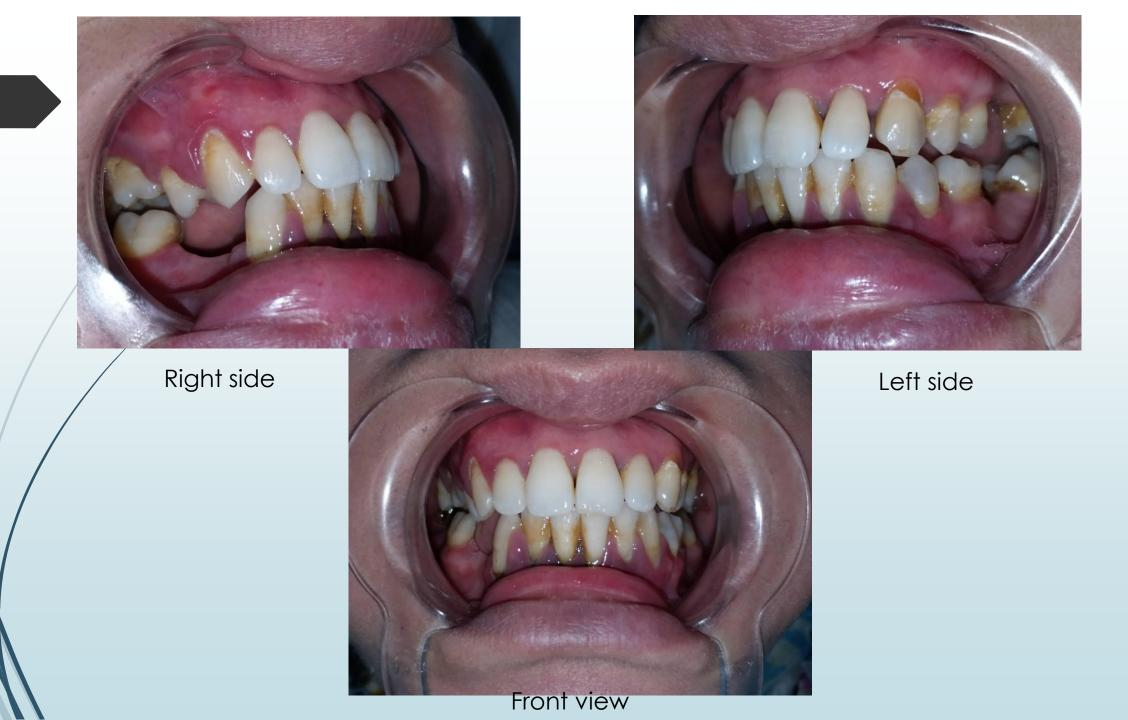

Lower arch Upper arch

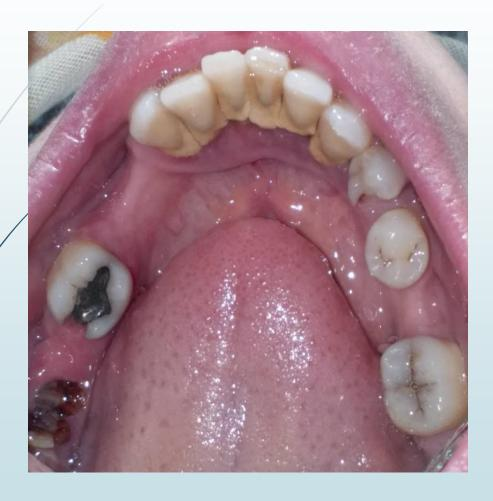

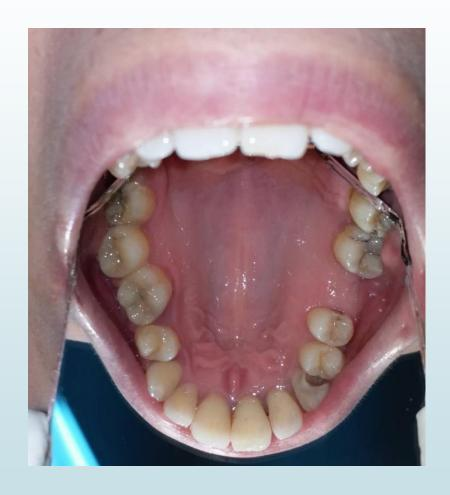

# Oral Hygiene Index

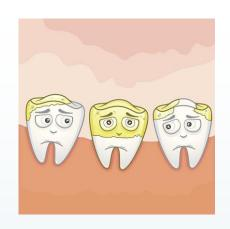

16	11	26	
2	1	2	
2	1	2	
46	31	36	

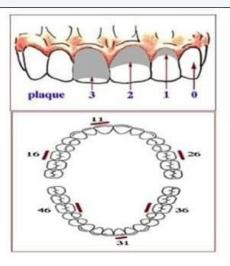

16	11	26	
1	0	1	
0	2	0	
46	31	36	

Plaque Index = 
$$\frac{10}{6}$$
 = .1..6.  
OHI-S=1.6.+0.6.= 2.2 Good (0-1.2),

Calculus Index=

Fair (1.3-3),

Poor (3.1-6)

#### Soft tissue examination

Gingival status color > bluish red

contour > scalloped with round margins and

blunt interdental papilla

consistency > soft and edematous

size > slight enlargement at upper right area

bleeding on probing > present

exudate > absent

stippling > absent

- **▶** Frenal attachment > Normal
- **► FREMITUS TEST** > Negative
- **►** Attached gingiva > Adequate.

#### Hard Tissue Examinations

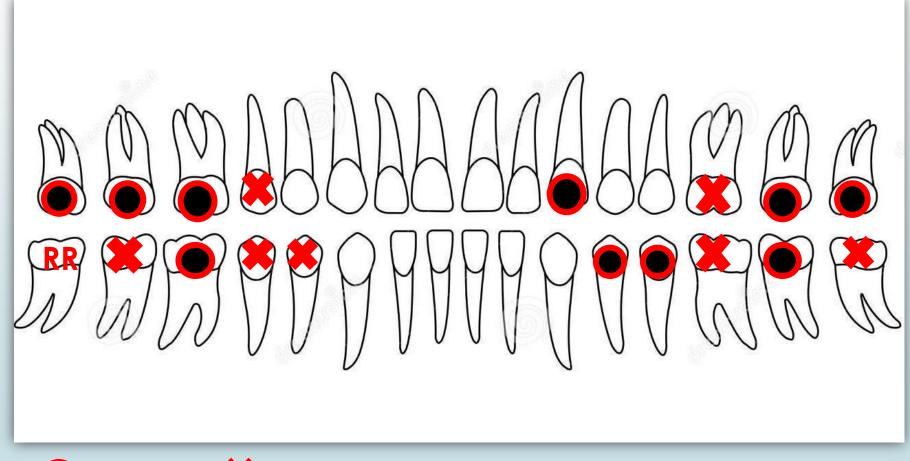





# D.D of Chief Complain

- Chronic periapical periodontitis
- Chronic periapical abscess

# Investigations

- **■** IOPA (48)
- Orthopantogram (OPG)

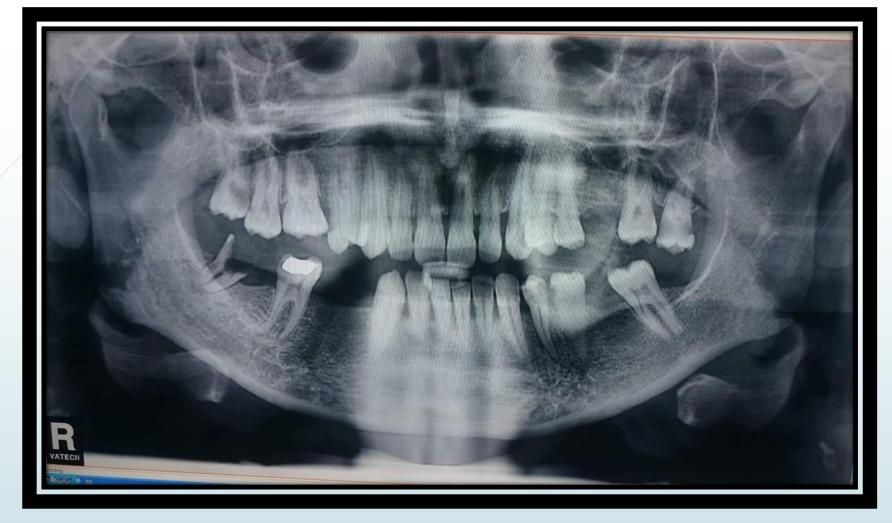

- Panoramic view showing maxillary and mandibular teeth with generalized moderate bone loss.
- Remaining root of lower right eight
- Radiolucency related to mesial and distal aspect of crown of upper left eight, mesial aspect of crown of lower left five and upper right eight, distal aspect of lower right six and lower left four.
- Radiopacity related to lower right six indicate restoration
- Missing teeth (15) (26) (36) (38) (44) (45) (47).
- Periapical radiolucency related to the root of lower left four.

# Final Diagnosis

- Chronic periapical periodontitis (48).
- Dental caries related to (18) (17) (16) (23) (25) (27) (37) (35) (34) (46).
- Generalized moderate chronic periodontitis.
- Kennedy's class II modification 2 (Lower arch)
- Kennedy's class III (Upper arch)



#### Treatment Plan

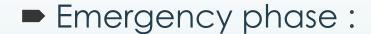

Extraction of lower right 8



#### ■ Phase I Therapy :

- Patient motivation and education about the importance of plaque control.
- Supra and sub gingival scaling and root planning.
- Diet sheet.

Re-evaluation of phase I

#### CON...

### ■Phase II Therapy (surgical phase)

- Extraction of non restorable teeth (18) (28)
- Gingivectomy.

#### ■Phase III Therapy (Restorative phase)

- RCT (34) (23) (46)
- Composite Restorations (17) (16) (23) (25) (27) (35) (37).
- Prosthetic Replacement :

```
ready made Metal post + Composite Core + PFM crown (46)
ready made fiber post + composite core + all ceramic crown (23) (34)
```

Removable Partial Denture for replacement (44) (45) (47) (36) (26)

#### CONT...

#### ■Phase IV Maintenance and recall:

Recall after 3 month and then after 6 months if maintenance achieved.



# Emergency Phase:



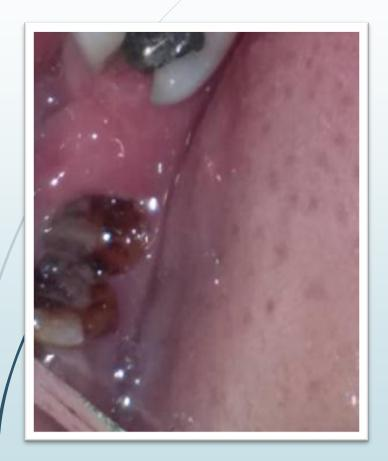



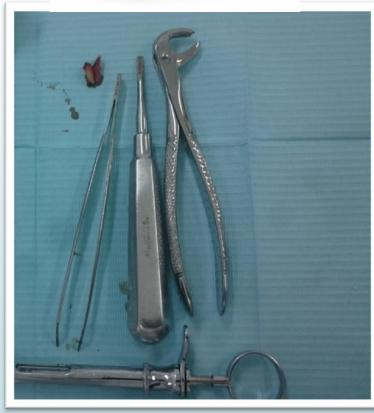

# Diet sheet analysis



نوع الوجبة	الوجبة	الساعة	الايام
فطور	شاهي وحليب+حلوه معجونه+كوب ماء	11:30	
غداء	مكرونه + سلاطه	2:30	السبت
عصريه	قهوة +مقروض+ماء	7:00	
عشاء	سندوتش بيض+عصير عنب	11:00	
فطور	شاهي وحليب + بسكويت بالشوكلاطه+ماء	9:00	الاحد
غداء	ارز + براك + سلاطة	1:00	3031
عصريه	قهوه + بسكويت بالشوكلاطة+ كوب ماء	5:30	
عشاء	سندوتش تن + عصير	11:00	
فطور	شاهي وحليب + بسكويت بالشوكلاطه+ ماء	9:00	الاثنين
غداء	كسكسي + سلاطة	3:00	
عصريه	قهوة + بسكويت بالشوكلاطه	6:30	
عشاء	سندوتش شاورما + عصير	11:30	



> It was discussed with the patient and encourage her good habits, tell her the effect of bad habits on her oral health and motivate her to take more care about her oral hygiene to keep her mouth healthy

# Scaling and root planning



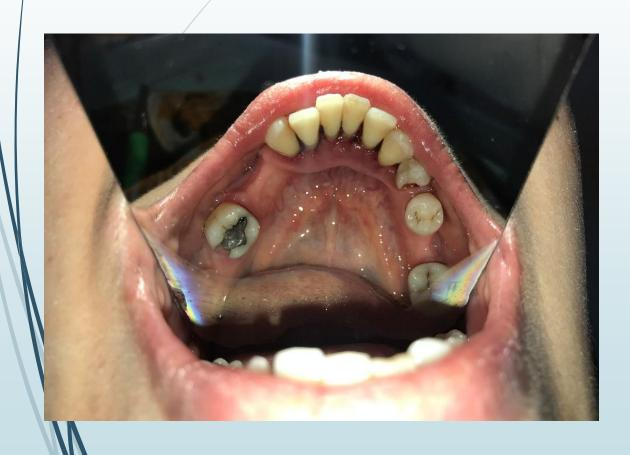

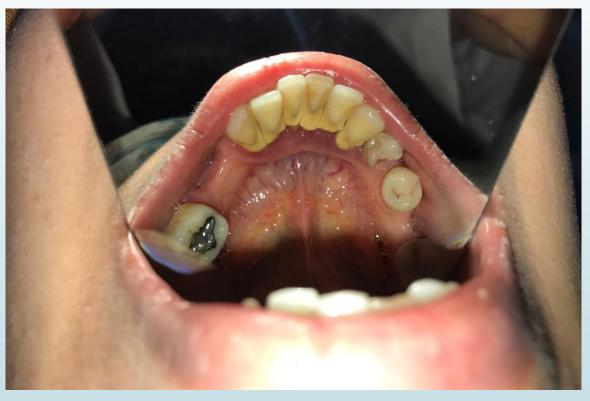

# Con..

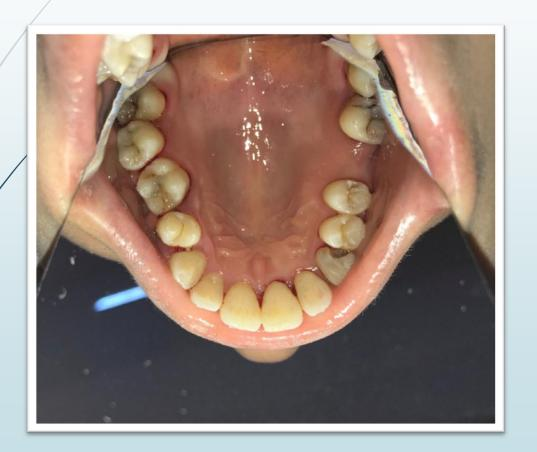

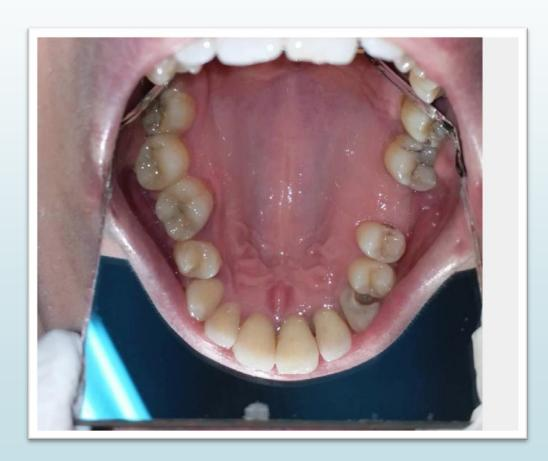

# Con..

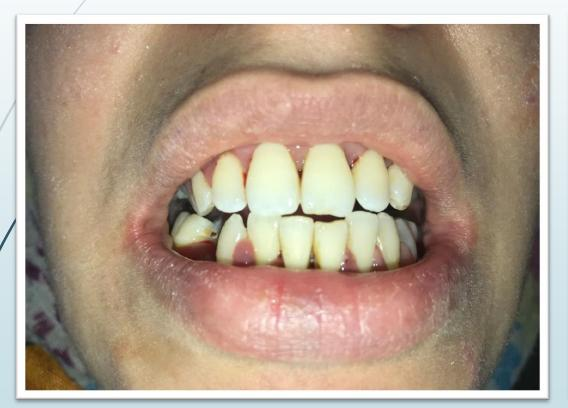

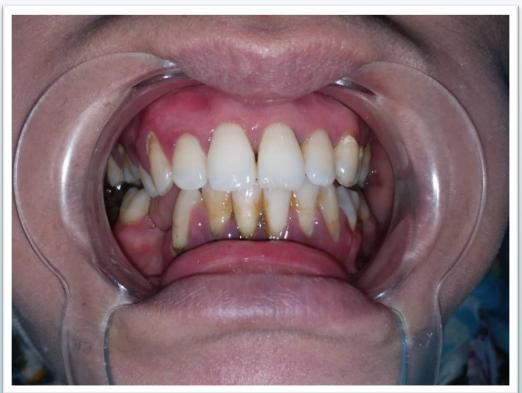

# Re-evaluation of phase I

- Patient showed improvement of oral hygiene.
- Improved gingival status.
- Reduction in pocket depth except in the lower anterior area.

# Surgical Phase

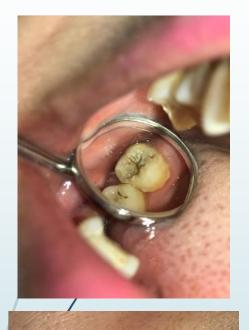

Extraction of non restorable teeth (18) (28)

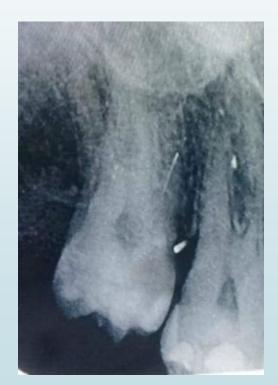

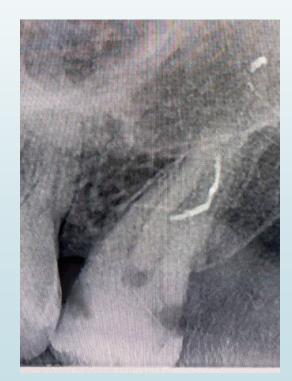

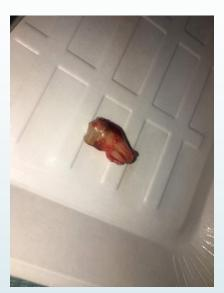

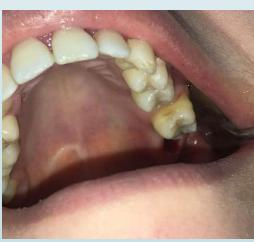

# Gingivetomy

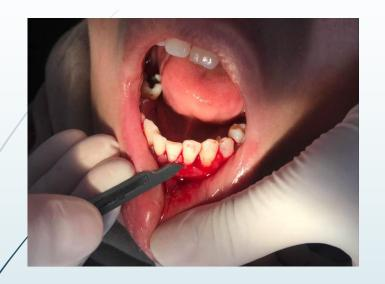

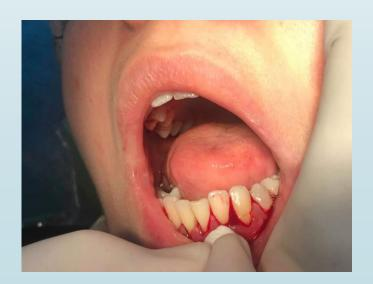

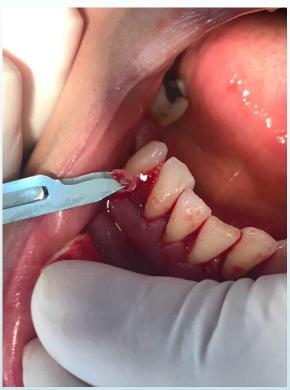

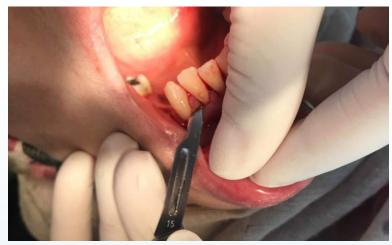

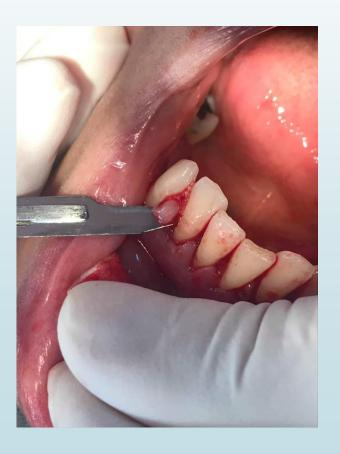

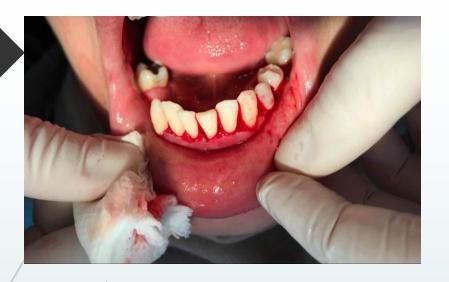

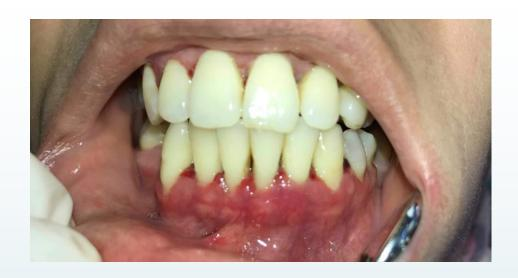

2 hours later

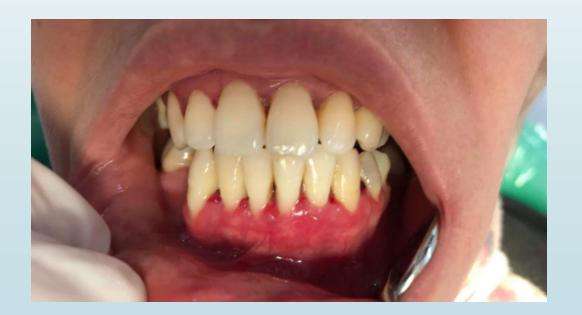

# Restorative phase

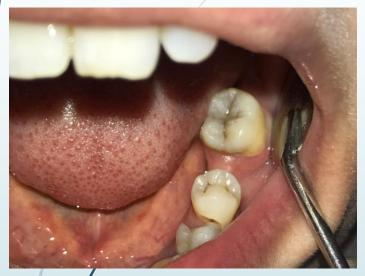

 Class I cavity restored with calcium hydroxide + composite restoration (37)
 (indirect pulp capping)

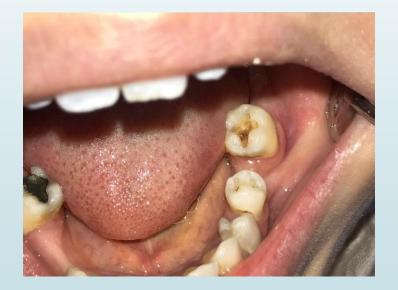

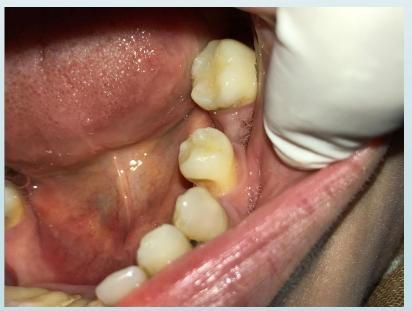

# Class I composite restoration (35)

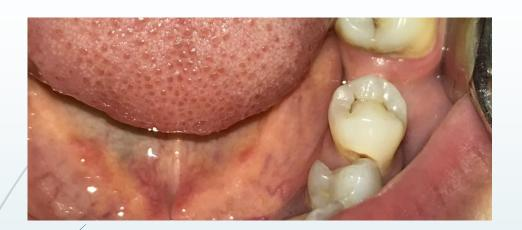

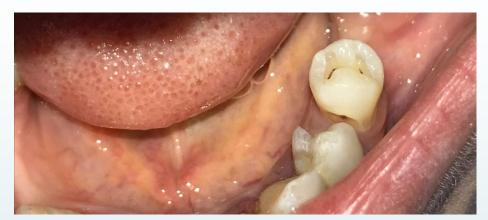

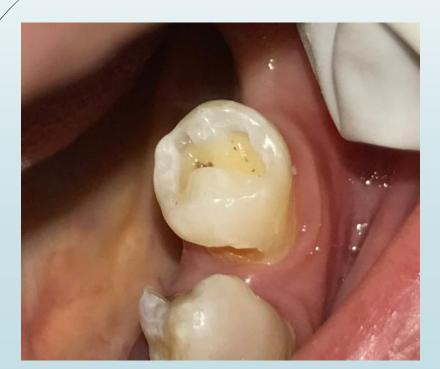

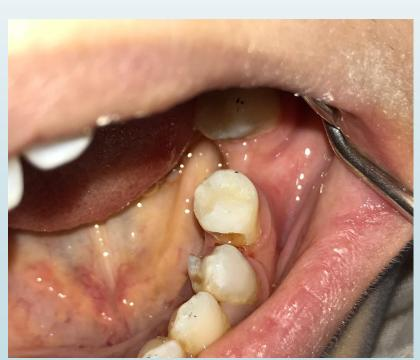

# Class V composite restoration (35)

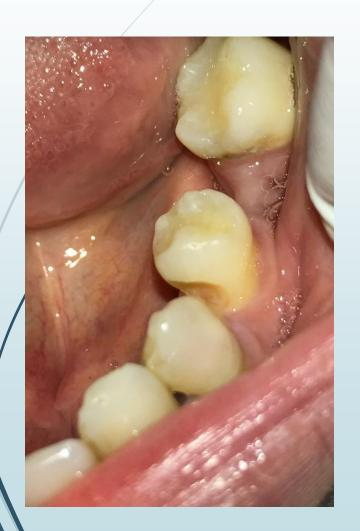

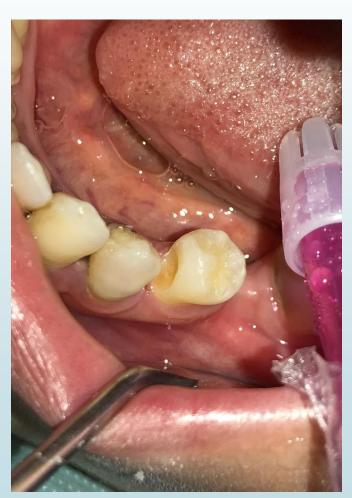

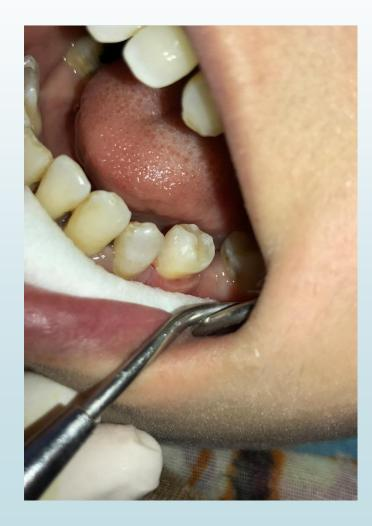

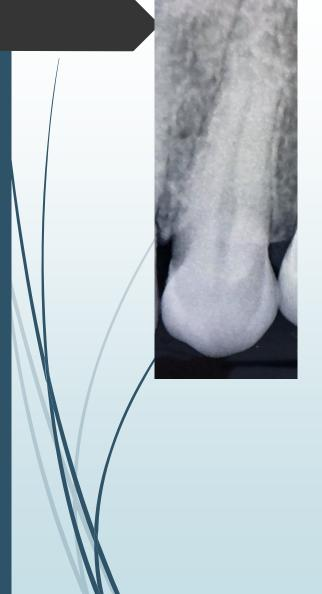

# RCT and class III Composite restoration (23)

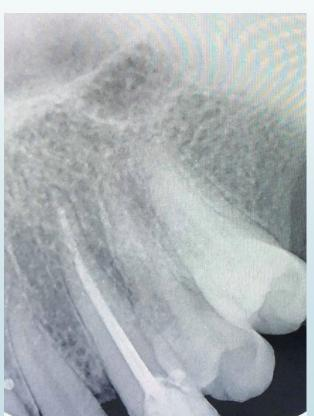

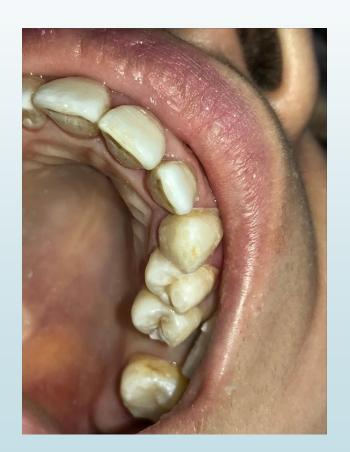

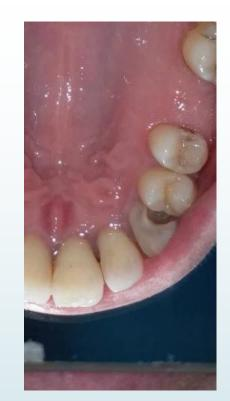

# Class V composite restoration (23)

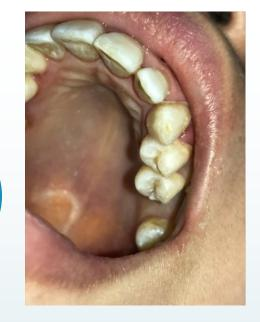

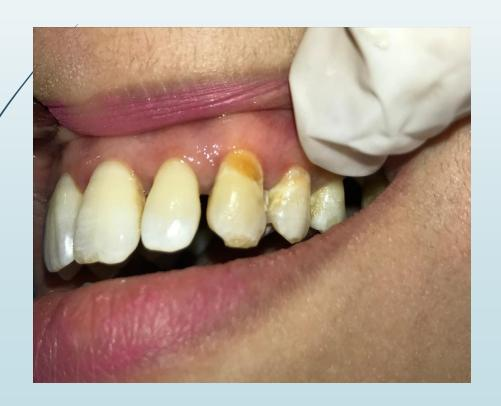

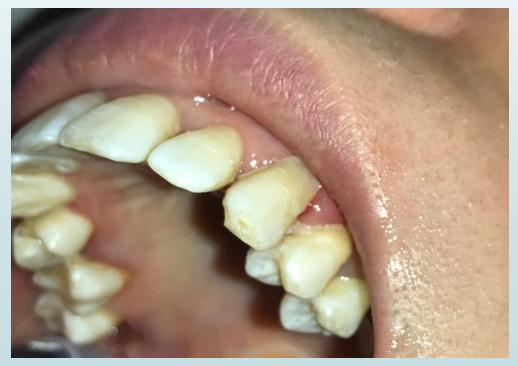

RCT (34)

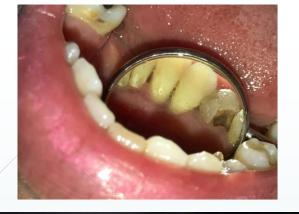

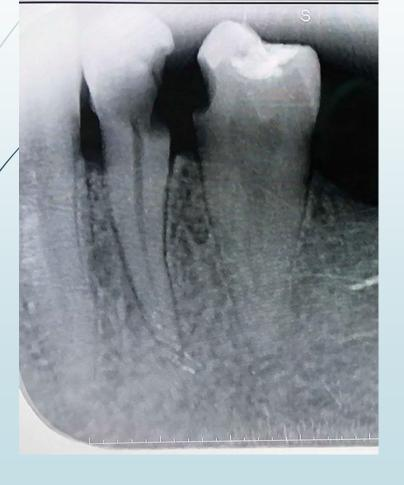

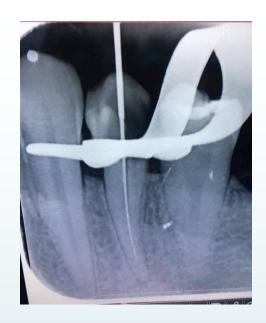

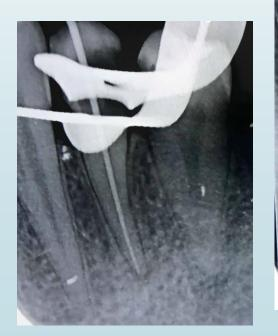

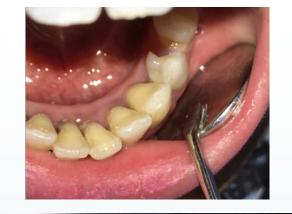

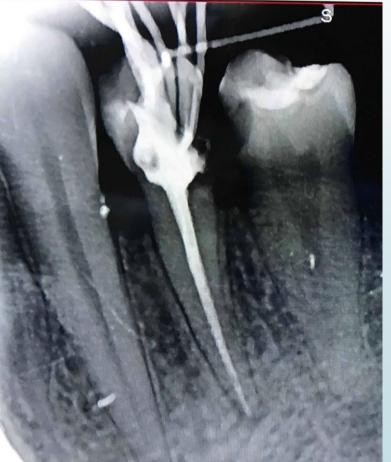

# RCT and composite build up (34) con...

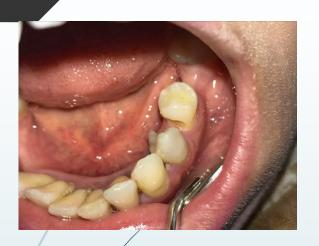

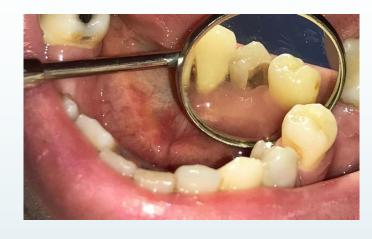

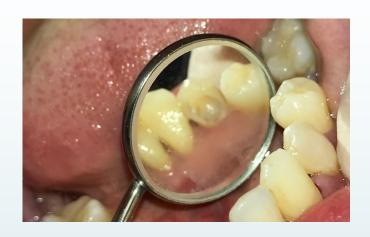

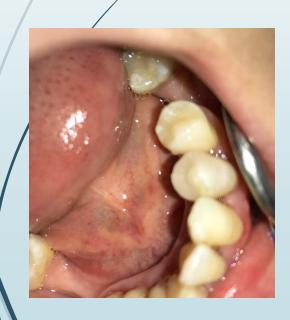

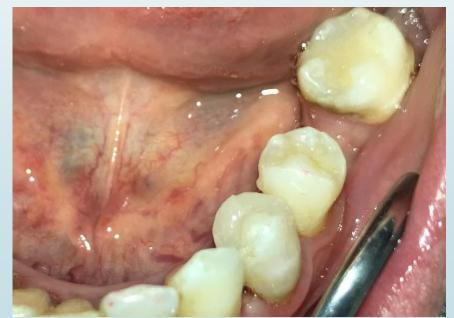

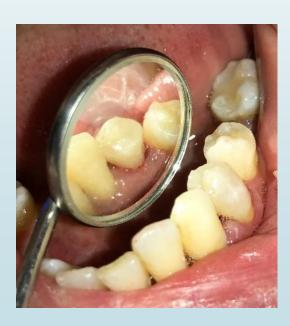

# Class I composite restoration (16) (27)

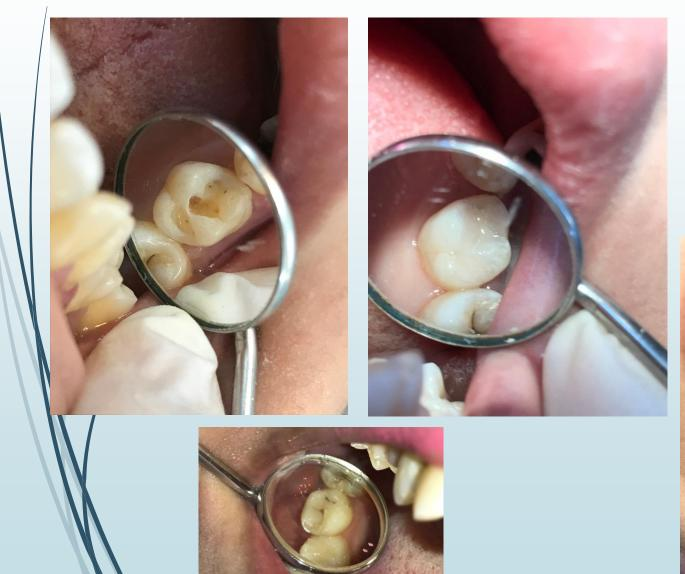

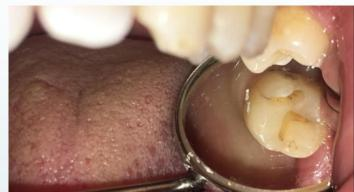

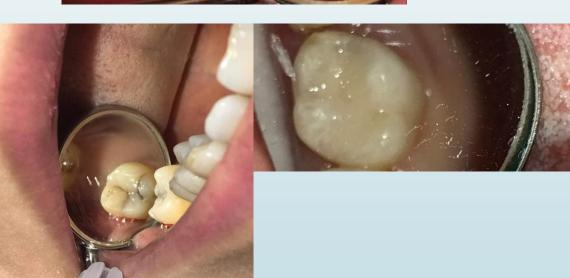

# RCT (46)

Pre operative

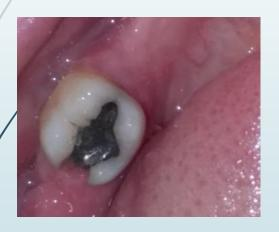

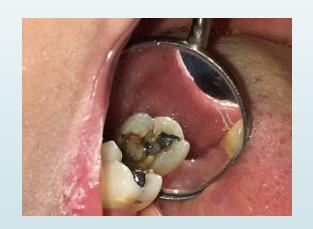

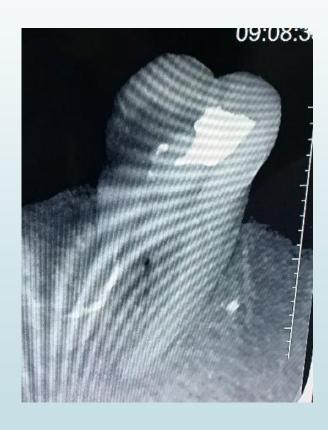

# RCT (46) Con...

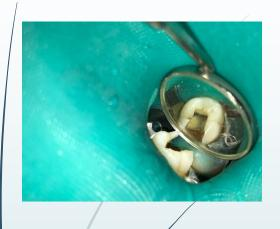

Pro-taper rotary system

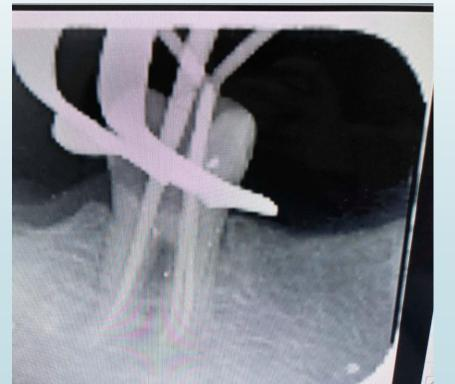

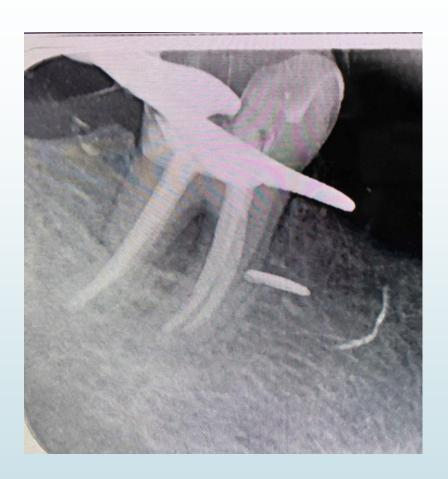

■ Prosthetic Replacement (46) (45) (36) (26)

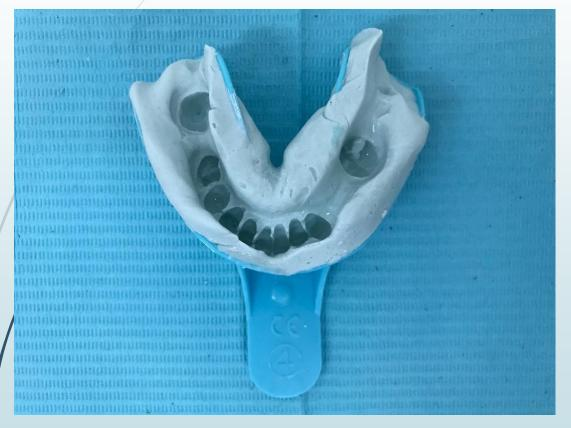

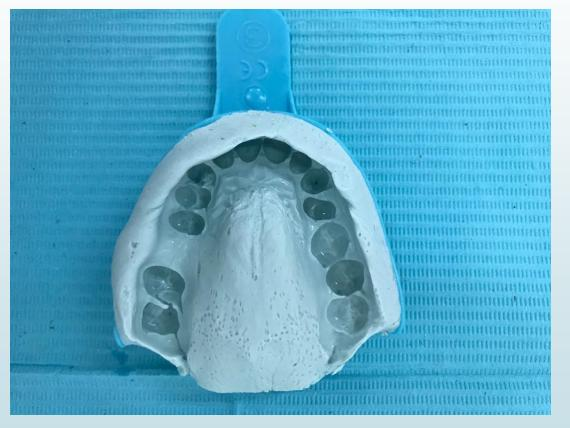

 Primary impression is taken using Alginate impression material

➤ Fabrication of ready made metal post + composite core build up and PFM crown (46)

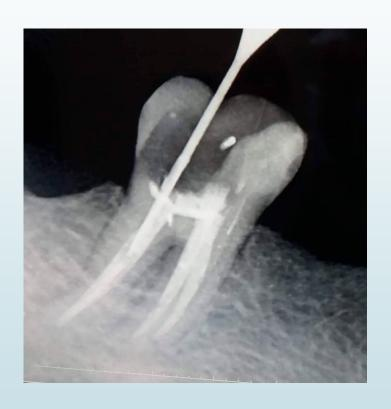

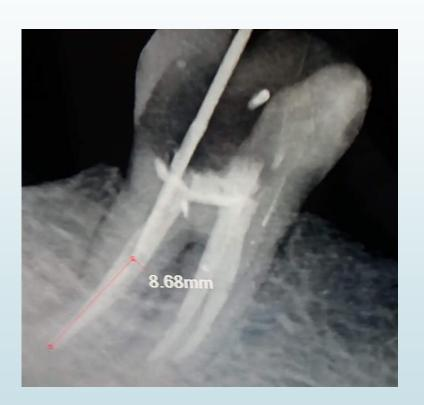

Post space preparation

➤ Fabrication of ready made metal post + composite core build up and PFM crown (46)

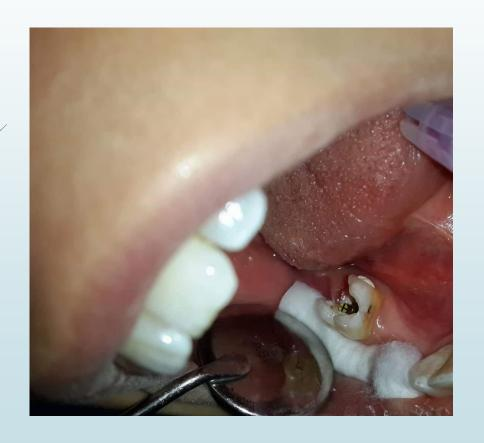

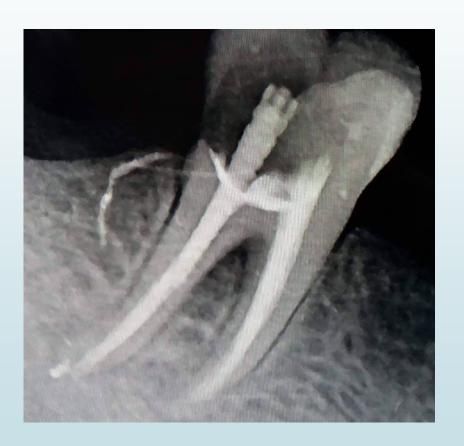

Post cementation

➤ Fabrication of ready made metal post+ composite core build up and PFM crown (46)

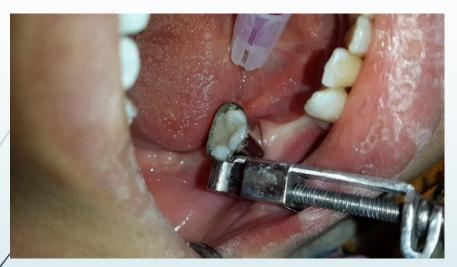

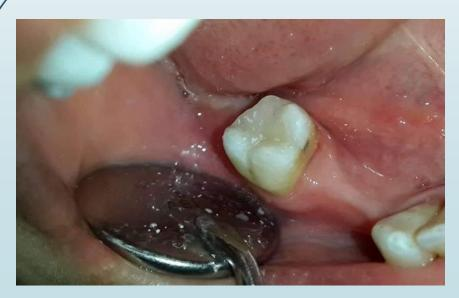

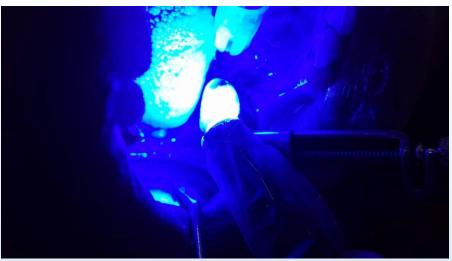

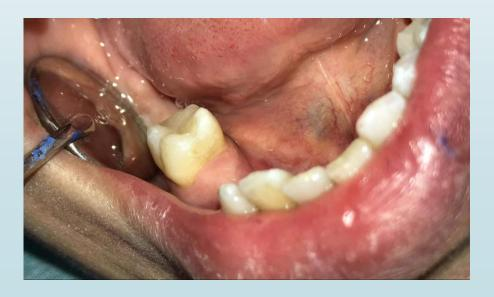

➤ Fabrication of ready made metal post+ composite core build up and PFM crown (46)

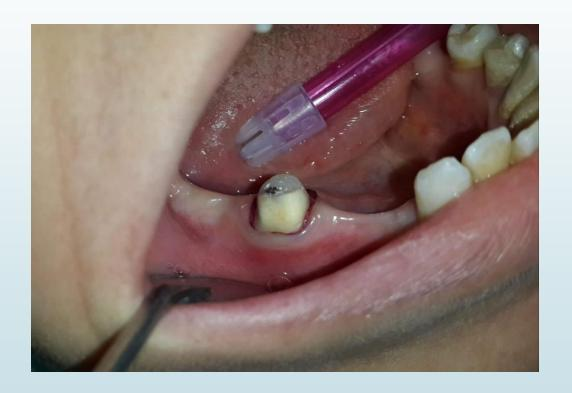

Preparation of tooth axially and occlusally and placement of retraction cord.

➤ Fabrication of ready made metal post+ composite core build up and PFM crown (46)

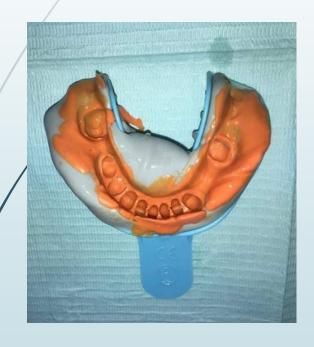

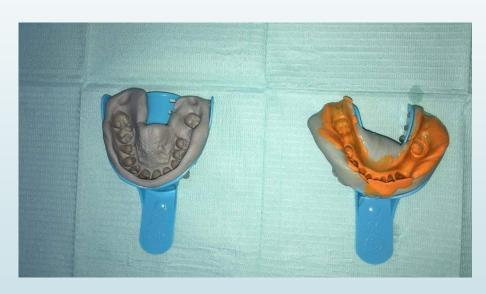

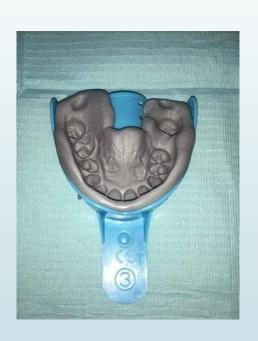

Final impression

➤ Fabrication of ready made metal post+ composite core build up and PFM crown (46)

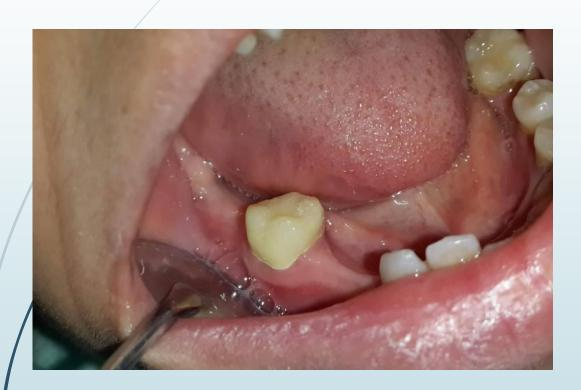

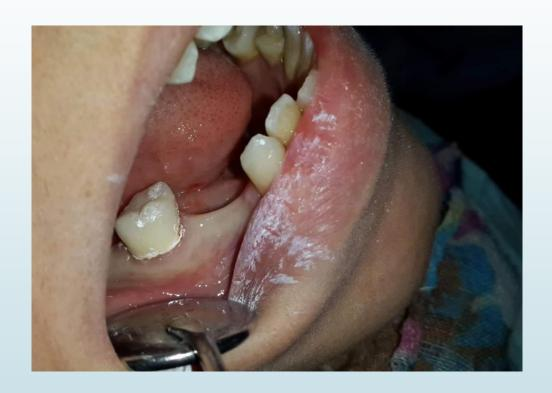

Temporary Crown

➤ Fabrication of ready made metal post+ composite core build up and PFM crown (46)

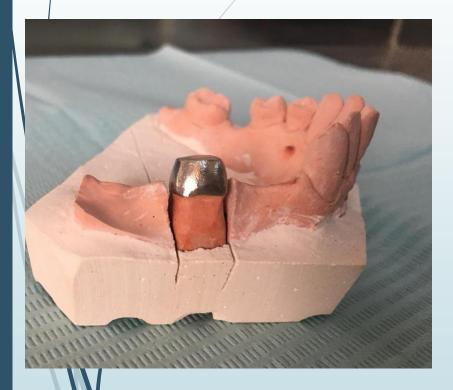

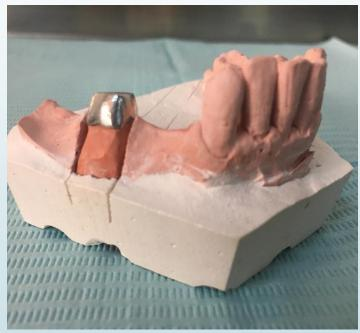

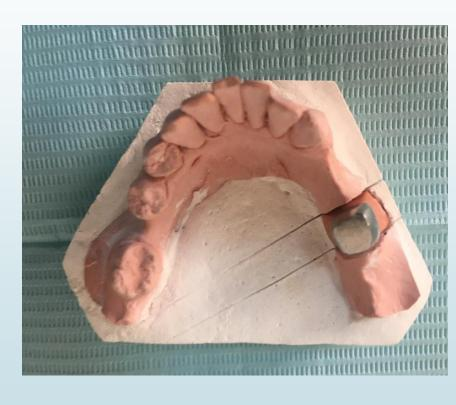

Metal Try in

Removable partial denture fabrication

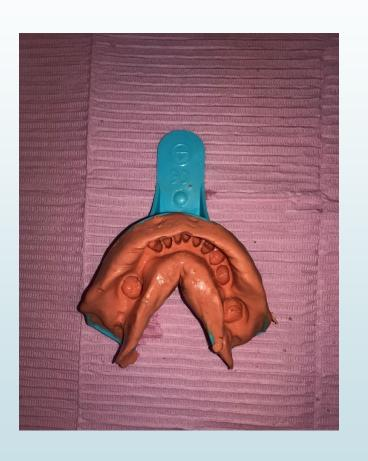

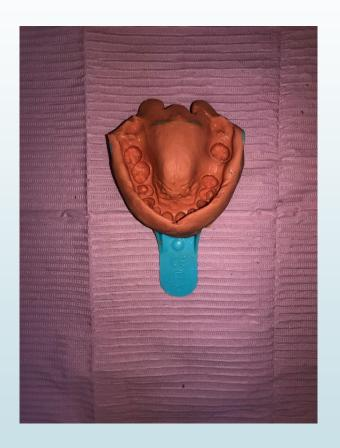

Primary impression is taken using Alginate impression material

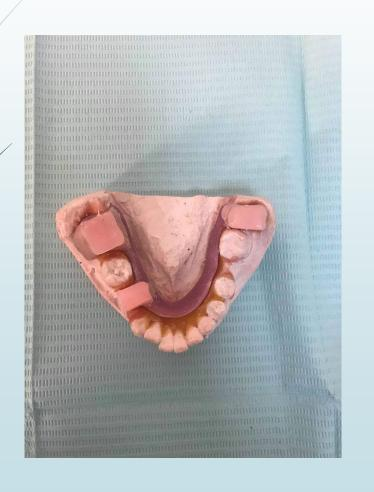

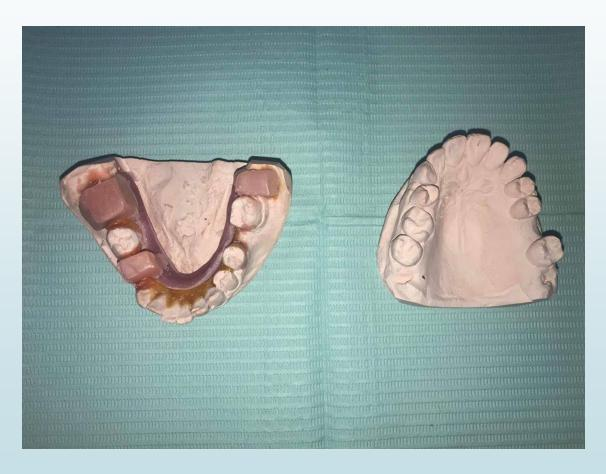

> Try in

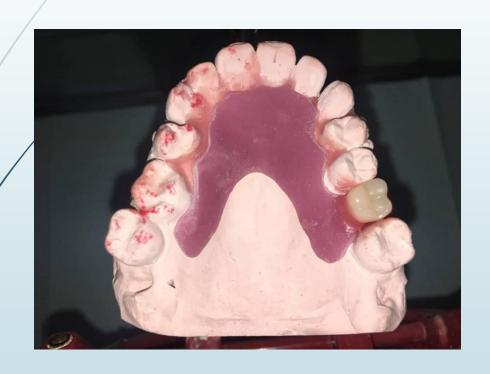

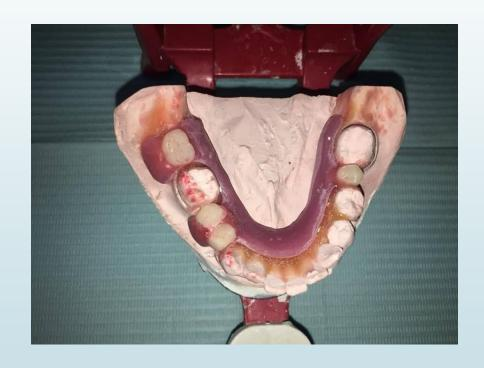

# > Try in

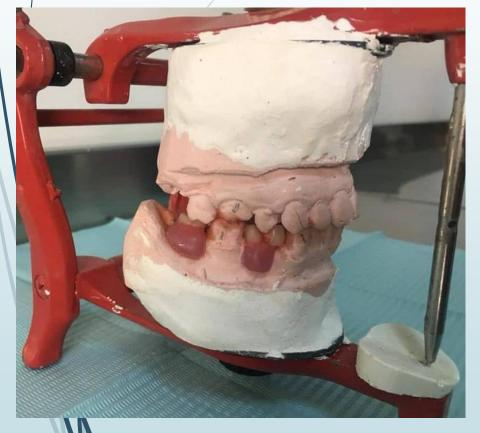

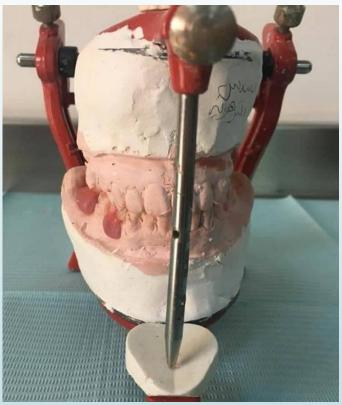





- The patient missed the appointment for the try-in
- The patient was contacted numerous times regarding completion of treatment however, she did not respond
- During the course of treatment, the patient was uncooperative in that she commonly missed appointments

Thank You!